

Scapula and Clavicle



Superior View



Anterior View



Inferior View

Clavicle

Superior View



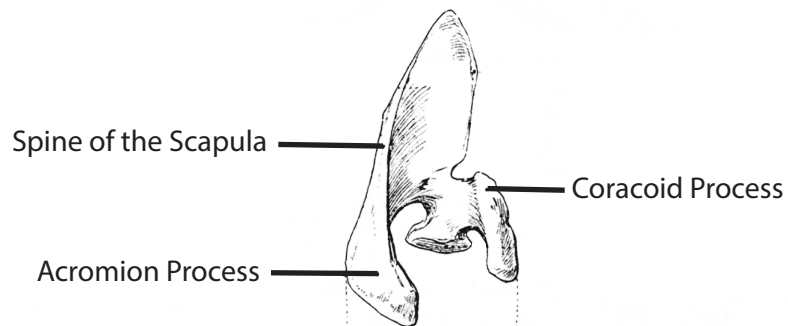

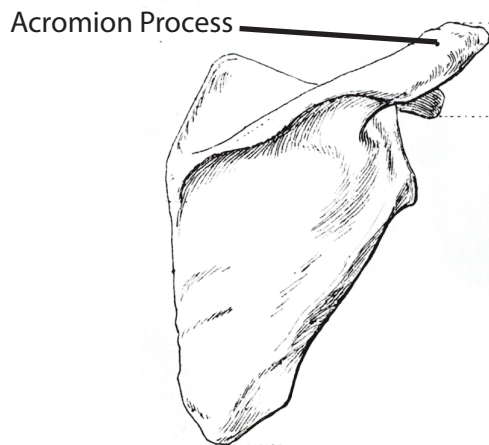

Posterior View



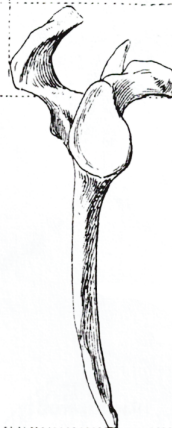

Lateral View



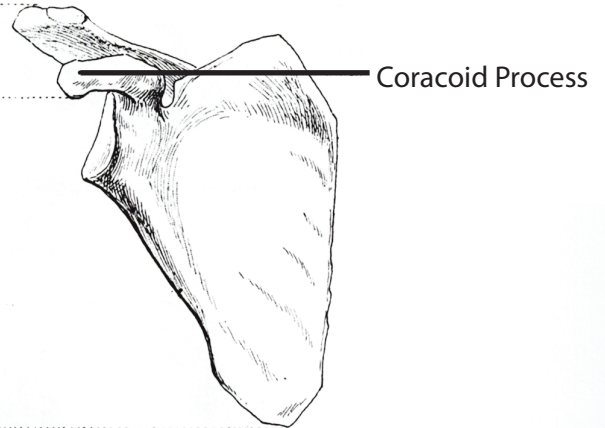

Anterior View



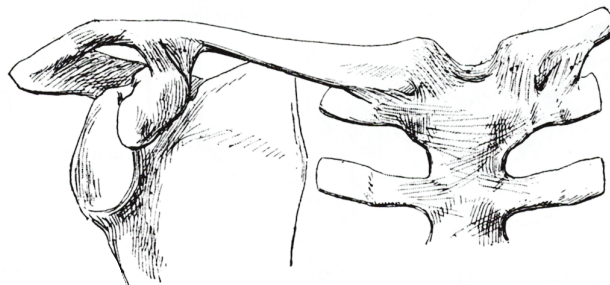

Articulations of the Clavicle