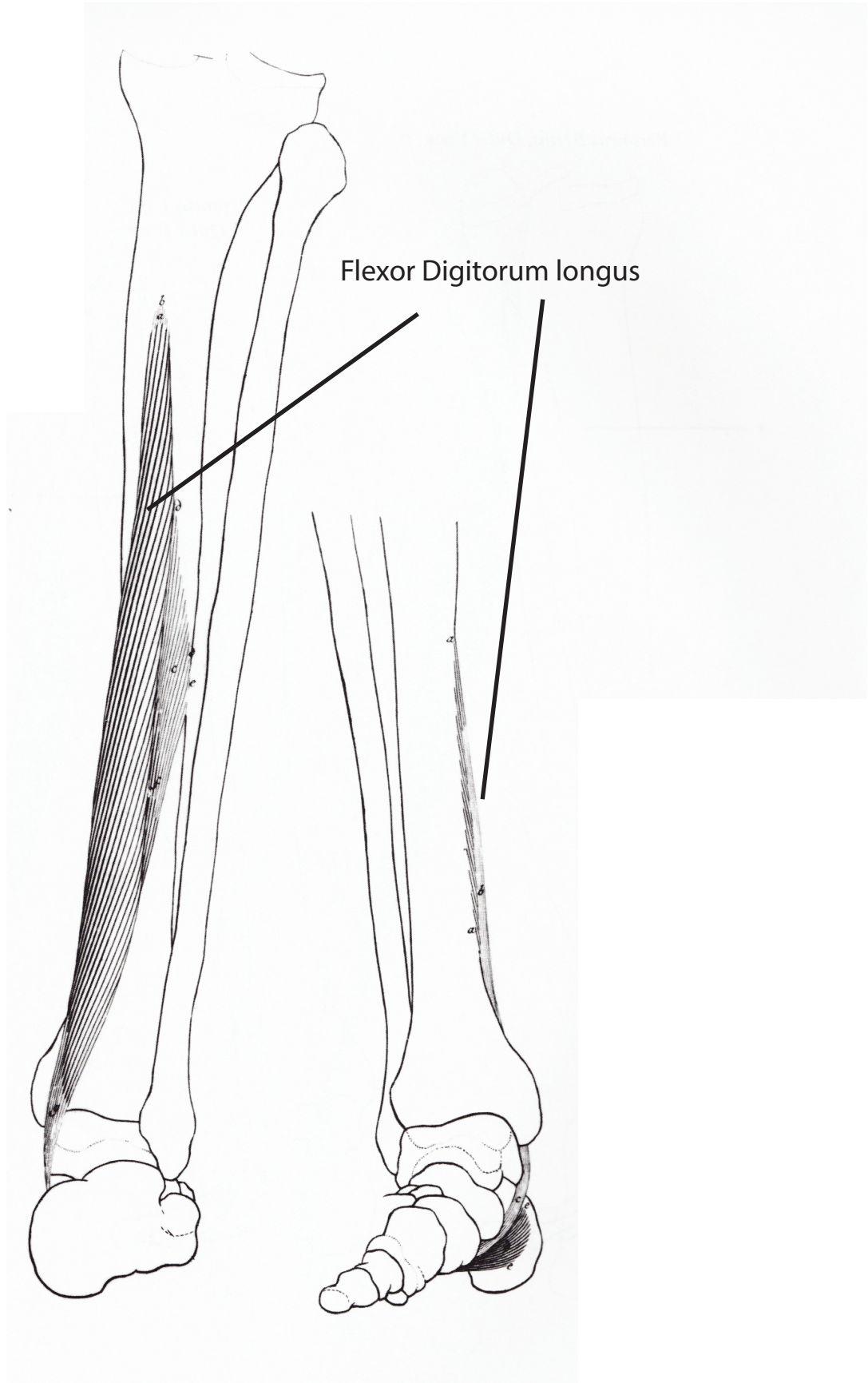
PERONEUS BREVIS AND PERONEUS LONGUS MUSCLES



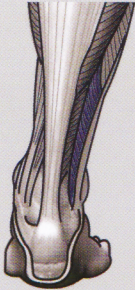

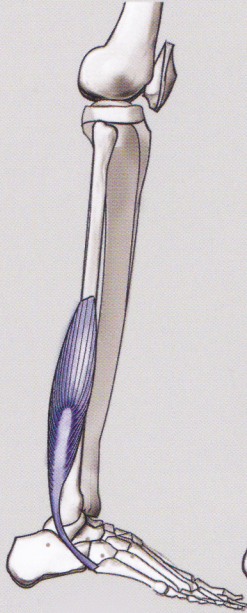

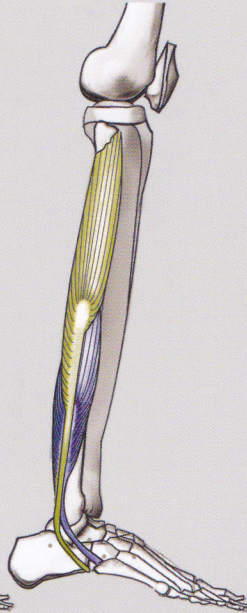

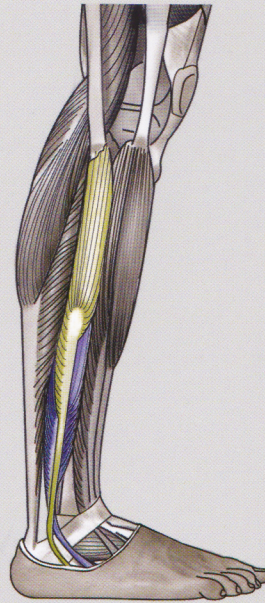

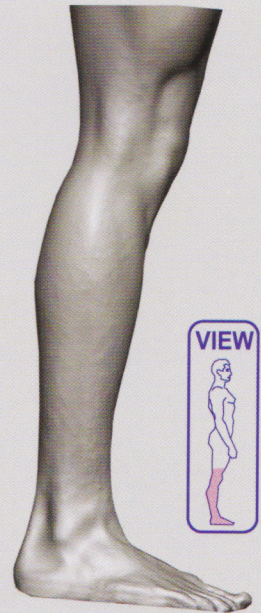

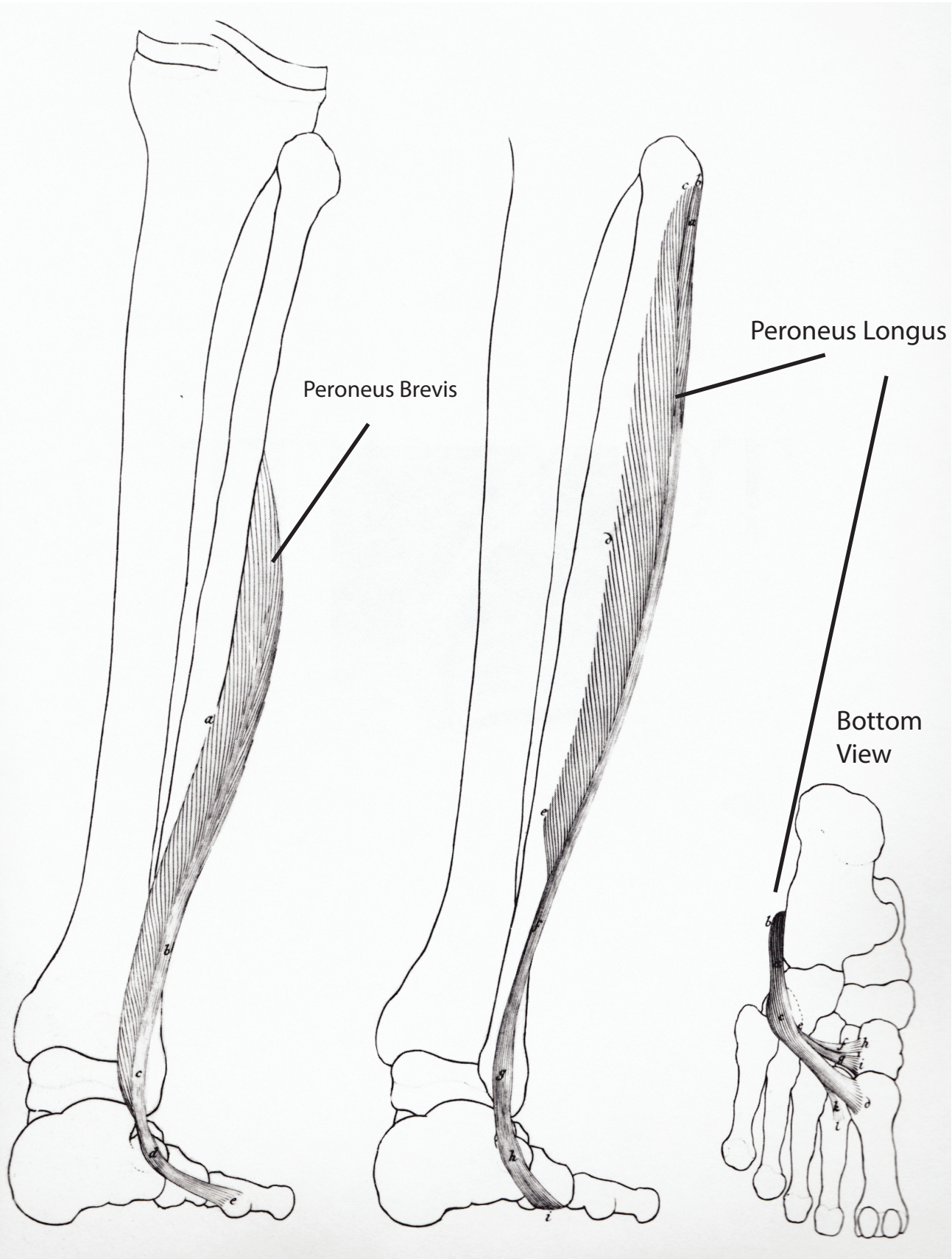

EXTENSOR DIGITORUM LONGUS AND **TIBIALIS ANTERIOR** MUSCLES





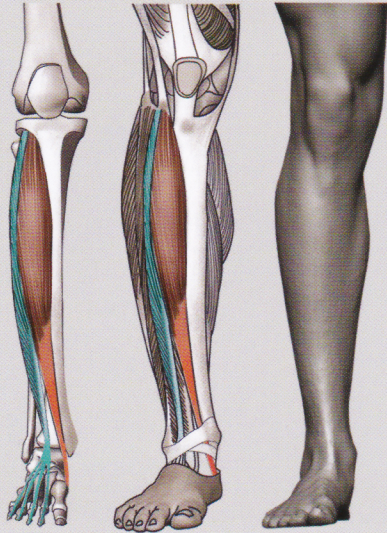

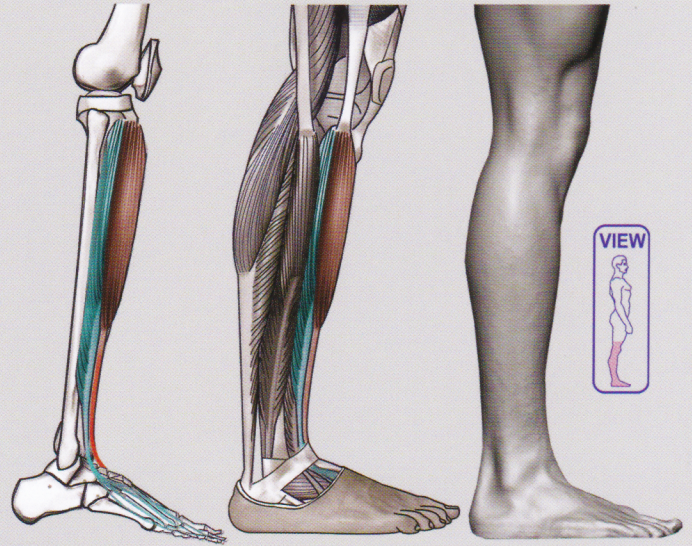

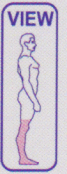

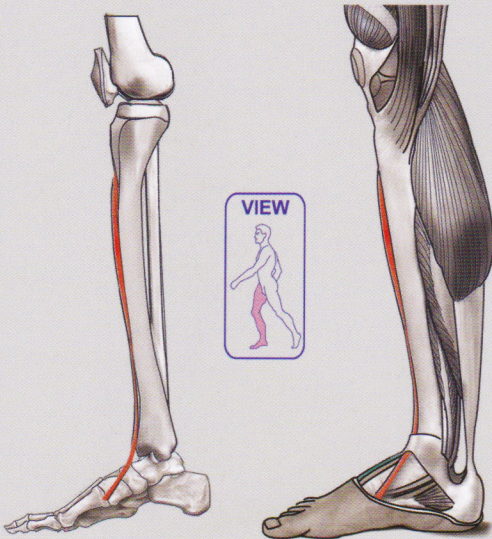

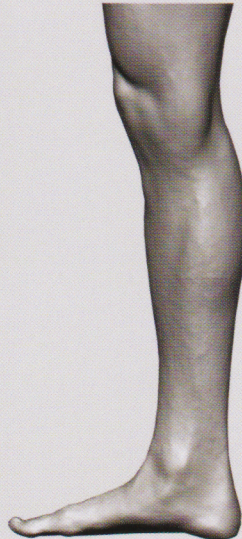

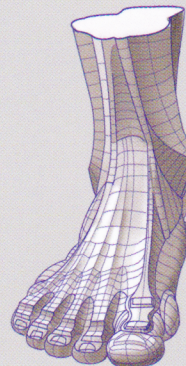

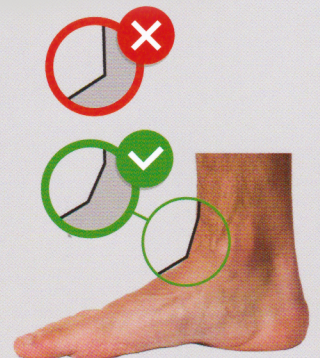

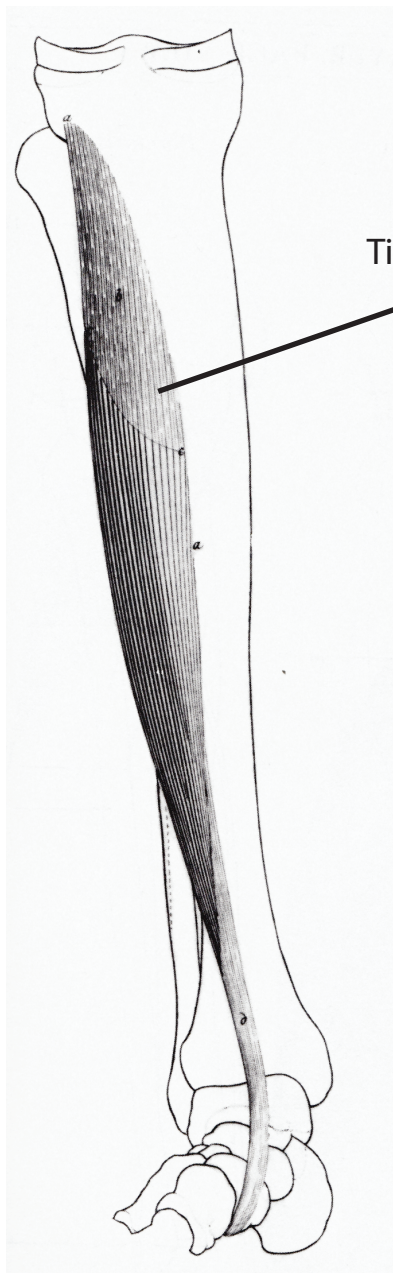

Tibialis Anterior



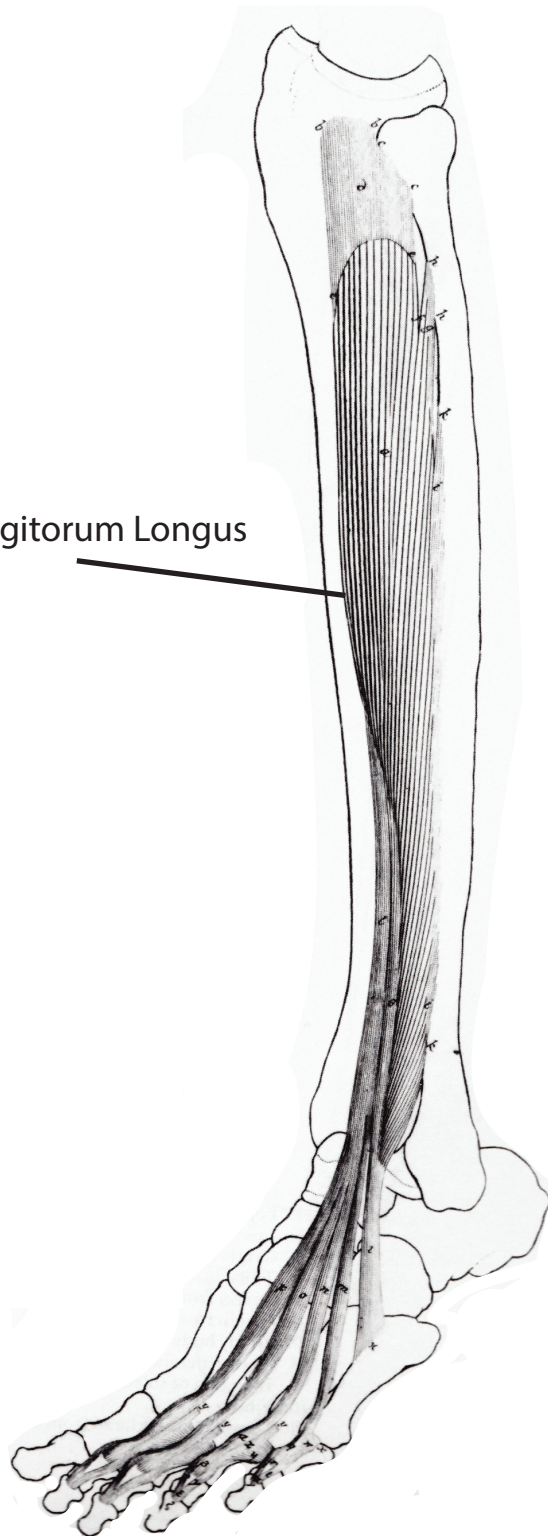

Extensor Digitorum Longus

THE CALF

(GASTROCNEMIUS AND SOLEUS MUSCLES)



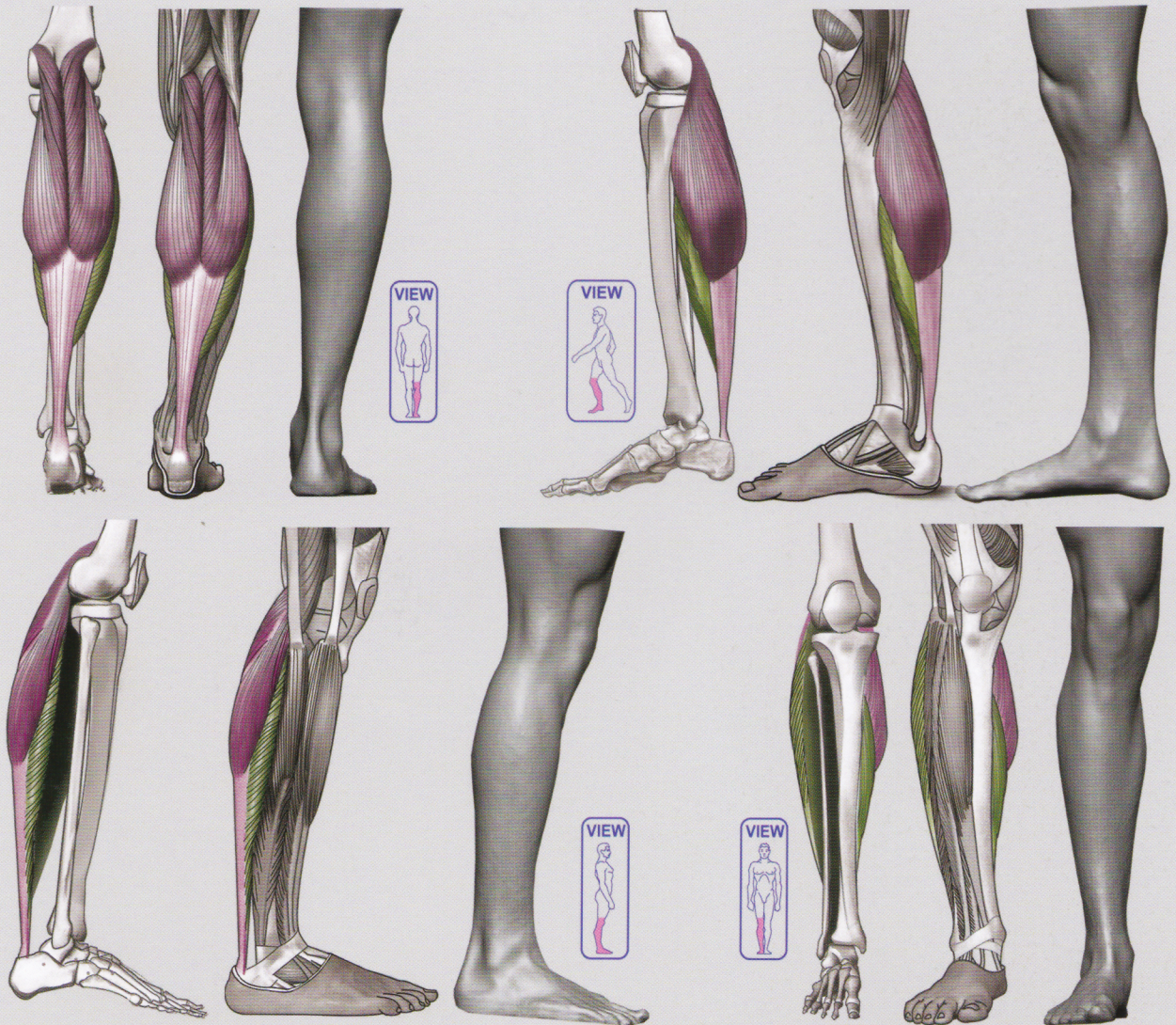

GASTROCNEMIUS MUSCLE IS THE LARGER CALF MUSCLE, FORMING A BULGE VISIBLE BENEATH THE SKIN. **THE GASTROCNEMIUS** HAS TWO PARTS OR "HEADS", WHICH TOGETHER CREATE ITS DIAMOND SHAPE. **THE SOLEUS** IS A SMALLER, FLAT MUSCLE THAT LIES UNDERNEATH THE **GASTROCNEMIUS** MUSCLE. CONNECTIVE TISSUE AT THE BOTTOM OF THE CALF MUSCLE MERGES WITH THE ACHILLES TENDON. THE ACHILLES TENDON INSERTS INTO THE HEEL BONE (CALCANEUS).



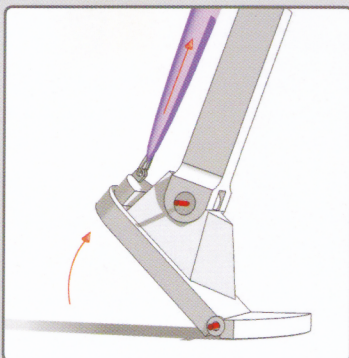

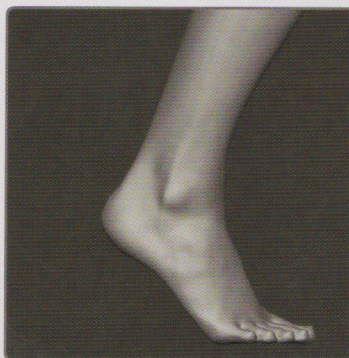

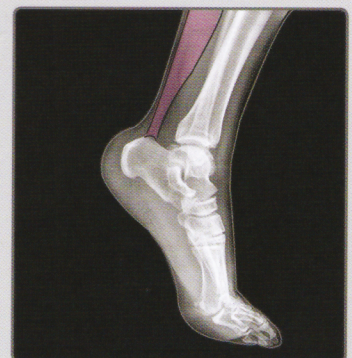

Soleus



Gastrocnemius

